Open Journal



Case Report

Nested Type Urothelial Carcinoma in the Upper Urinary Tract

Villalba Bachur Roberto F, MD*; Chemi Joaquin, MD; Longo Emilio, MD

Urology Department, Complejo Médico Churruca Visca, Buenos Aires, Argentina

*Corresponding author

Villalba Bachur Roberto F, MD

Urologist, Urology Department, Complejo Médico Churruca Visca, Buenos Aires, Argentina; Tel. +5493878645281; E-mail: robybachur@gmail.com

Article Information

Received: June 26th, 2020; Revised: August 9th, 2020; Accepted: August 10th, 2020; Published: August 17th, 2020

Cite this article

Villalba Bachur Roberto F, Joaquin C, Emilio L. Nested type urothelial carcinoma in the upper urinary tract. *Urol Androl Open J.* 2020; 4(2): 30-33. doi: 10.17140/UAOJ-4-129

ABSTRACT

We report an atypical clinical case of an infrequent subtype of upper tract urothelial carcinoma (UTUC), with a nested variant. It is an infrequent histological subtype with poor prognosis. Laparoscopic left nephroureterectomy and adjuvant chemotherapy (AC) with good outcomes were performed.

Keywords

UTUC; Adjuvant chemotherapy; Nested variant urothelial carcinoma (NVUC).

INTRODUCTION |

Upper tract urothelial carcinoma (UTUC) includes any malignant tumors derived from the urothelium between the level of the renal pelvis and the distal ureter.

The vast majority of tumors from the upper tract are of urothelial origin (>90%). They can present as carcinoma *in situ* (CIS), as papillary or sessile lesions, and as solitary lesions or in a multifocal pattern.¹

Urothelial carcinomas (UC) appear in the renal pelvis, ureter, or urethra much less frequently than in the bladder. In 2004, the World Health Organization (WHO) added histological variants of UC, which included lymphoepitheliomatoid cells, sarcomatoid, plasmacytoid, microcystic, micropapillary, nested, and small cell, each with different biological behaviors.

The nested variant urothelial carcinoma (NVUC) is an uncommon histological type described as an invasive form of UC, ^{2,3} with an estimated incidence of 0.3%.⁴ It is characterized by a nested pattern, with a low-grade histological appearance with aggressive biological behavior, ^{5,6} islets of atypical, soft urothelial cells that strongly simulate von Brunn's nests and invade the lamina propria or deeper. ^{2,3}

CLINICAL CASE

A clinical case of a 70-year-old man with a medical history of hypertension and a former tobacco user is presented.

He was admitted to hospital with colic-type left lumbar pain associated with a single episode of gross hematuria without clots. He had experienced a similar clinical episode 2-months before which was self-limiting, so he did not consult. Urine analysis

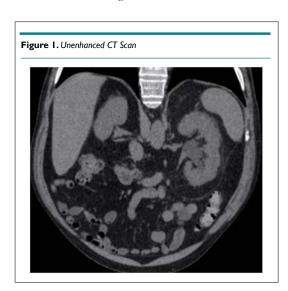

©Copyright 2020 by Villalba Bachur Roberto F. This is an open-access article distributed under Creative Commons Attribution 4.0 International License (CC BY 4.0), which allows to copy, redistribute, remix, transform, and reproduce in any medium or format, even commercially, provided the original work is properly cited.



showed microhematuria. Abdominal ultrasound reported a 16 mm diameter left pelvicalyceal dilation. Abdomen and pelvis computerized tomography (CT) scan showed an enlarged left kidney associated with thickening of the anterior and posterior pararenal fascia and pelvicalyceal dilatation associated with a non-calcified soft tissue density in the region of the pelvis and the left proximal ureter (Figure 1). A contrast enhanced study confirmed the presence of an endoluminal filling defect with a soft tissue density and marked delay of contrast drainage from the left kidney (Figure 2).

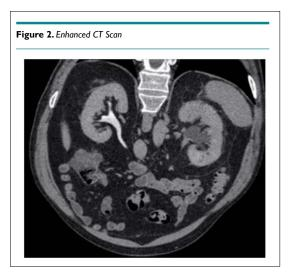

Due to the acute presentation and intense pain, cystoscopy and left ascending pyelography were performed, which demonstrated a 4 cm uretero-pyelicstricture, moderate pelvicalyceal, and marked delay in contrast evacuation. Ureteroscopy revealed the strictured segment with inability to progress a 6 and 4.8 French ureteral catheters. Cytology and distal biopsy of the stenosed area was taken with negative results for atypia. Left percutaneous nephrostomy and nephroscopy were performed with no apparent evidence of injury, but without being able to cross the ureteropelvic junction stricture.

Two weeks later, an exploratory laparoscopy was performed, which showed uretero-pelvic junction with inflammatory characteristics,. The decision was made to perform a segmental resection of the proximal ureter. Frozen section were taken but the pathology report was not definitive.

Due to the extensive involvement of the ureter, renal pelvis, the difficulty of subsequent reconstruction and, eventually, the high clinical suspicion of a neoplastic process, a left nephroureterectomy with a laparoscopic bladder cuff was performed.

The definitive pathological report was invasive urothelial carcinoma with characteristics compatible with a nested variant (nested), located in the renal pelvis with complete invasion of the wall, including the muscularis and peri-pelvic adipose tissue. The final pathology report showed focal tumor infiltration of the ureteral segment with a distal margin free of tumor involvement.

The renal parenchyma was tumor-free, pathological staging was pT3; Nx (Figures 3 and 4).

Figure 3. H&E 40xPanoramic

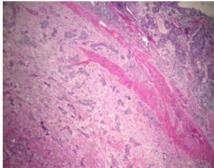

Urothelial epithelium with an increase in the number of its strata with moderate nuclear atypia, irregularly infiltrates the lamina propria with the presence of nests including muscular tunica and adipose tissue.

Figure 4. H&E 400x

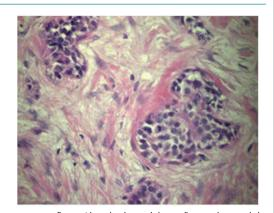

The nests are confluent with each other, and the smaller ones have angled or blunt contours. Tumor cells have only mild atypia (mild pleomorphism, slightly increased N/C ratios, occasional prominent nucleoli, rare mitotic figures).

One-month later, laparoscopic left retroperitoneal lymphadenectomy was performed. Thirteen lymph nodes were removed with a negative result.

Adjuvant chemotherapy (AC) was performed with cisplatin and gemcitabine due to the high risk nature of the cancer, with a good clinical response.

DISCUSSION AND CONCLUSION |-

Nested variant urothelial carcinoma is an atypical histological variant with a high potential of malignancy. The vast majority of reported cases refer to their being found in the bladder. Approximately 50% are around ureteric orifices. 1,7,8

Despite its low-grade appearance in morphology, NVUC appears to behave like a high-grade tumor, at least in the bladder.^{2,3} The World Health Organization (WHO) has reported that 70% of patients died 4 to 40-months after diagnosis, despite treatment.² According to microscopic characteristics, NVUC nests may show



a microcystic or cribriform pattern and rarely small tubules.^{8,9} Mild anisonucleosis and relatively soft chromatin are evident with a tendency to increase atypia with increasing invasion at depth. The cytological characteristics of the nested variant are subtle and can be confused with reactive changes, and are therefore lost in urine cytology.¹⁰ Furthermore, the preference of this variant of submucosal growth over exophytic growth may be the reason for the absence of urinary signs and symptoms that lead to a possible delay in diagnosis.

Differential diagnoses that can be made are benign, such as Von Brunn's nests, glandular cystitis, cystitis cystica, and malignant, such as carcinoid or paraganglioma.^{8,11}

In their review, Veskimäe et al reported similar oncological outcomes after radical cystectomy in patients with nested variant compared with pure urothelial carcinoma in bladder. ¹²

According to European Association of Urology (EAU) 2020 guidelines, the case reported was a high risk UTUC and radical nephroureterectomy with bladder cuff is the standard treatment for those cases, regardless the tumor location. ¹³ In high risk cases, retroperitoneal lymphadenectomy improves the cancer specific survival and reduces the risk of local recurrence ¹⁴ even in clinically ¹⁵ and pathologically ¹⁶ node negative patients

Recently Birtle et al published the results of the perioperative chemotherapy w. surveillance in upper tract urothelial cancer (POUT) trial, a phase 3, randomized clinical trial comparing platinum-based peri-operative adjuvant chemotherapy w. surveillance in high-risk UTUC patients. The results showed a statistically significant benefit in favor of chemotherapy, with a 55% decrease in the relative risk of disease recurrence or death (HR 0.45, 95% CI 0.30-0.68; log-rank p=0.0001). However, in the absence of evidence based treatment for with patients with NVUC alone. 4,17,18 radical surgery remains the treatment of choice. 19

Seisen et al published an observational study of 3,253 patients diagnosed with UTUC, T3/T4 N0, or N+ staging who underwent radical nephroureterectomy, and subsequently studied the follow-up of patients who underwent adjuvant chemotherapy and those who were observed. They showed a greater overall survival for the AC group over the observation (47.41-months vs. 35.78-months; p>0.001)²⁰

Controlled clinical trials evaluating the role of chemotherapy in UTUC with histological variants are needed.

To conclude, NVUC is a histologically unique tumor, which should not be confused with other tumours, due to its poor prognosis. Currently, the action protocol for this specific diagnosis is not standardized given its low incidence, but in principle, radical surgery would be indicated with patient, clinical, imaging and endoscopic follow-up.

CONSENT |

The authors have received written informed consent from the patient.

FINANCIAL DISCLOSURE

There are no funding sources.

CONFLICTS OF INTEREST

The authors declare that they have no conflicts of interest.

REFERENCES |-

- 1. Murphy WM. Diseases of the urinary bladder, uretes and renal pelves. In: Eble JN, Epstein J, Sesterhenn I, Sauter G, eds. *Urological Pathology*. Philadelphia, USA: Saunders Publishers; 1997.
- 2. Infiltrating urothelial carcinoma. In: Eble JN, Sauter G, Epstein JI, et al, eds. World Health Organization Classification of Tumors: Tumors of the Urinary System and Male Genital Organs. Lyon, France: IARC Press; 2004: 93-110.
- 3. Cardillo M, Reuter VE, Lin O. Cytologic features of the nested variant of urothelial carcinoma: a study of seven cases. *Cancer*. 2003; 99: 23-27. doi: 10.1002/cncr.10955
- 4. Xiao GQ, Savage SJ, Gribetz ME, Burstein DE, Miller LK, Unger PD. The nested variant of urothelial carcinoma: clinicopathology of 2 cases. *Arch Pathol Lab Med.* 2003; 127(8): e333-e336.
- 5. Domanowska E, Jozwicki W, Domaniewski J, Golda R, Skok Z, WiÊniewska H, et al. Muscle-invasive urothelial cell carcinoma of the human bladder: Multidirectional differentiation and ability to metastasize. *Hum Pathol.* 2007; 38(5): 741-746. doi: 10.1016/j. humpath.2006.11.001
- 6. Liedberg F, Chebil G, Davidsson T, Gadaleanu V, Grabe M, Mansson W, et al. The nested variant of urothelial carcinoma: a rare but important bladder neoplasm with aggressive behavior Three case reports and a review of the literature. *Urol Oncol.* 2003; 21(1): 7-9. doi: 10.1016/S1078-1439(02)00201-6
- 7. Ooi SM, Vivian J, Sinniah R, Troon S. Nested variant of urothelial carcinoma: A rare presentation. *Urology.* 2006; 67: 843-845. doi: 10.1016/j.urology.2005.10.002
- 8. Volmar KE, Chan TY, De Marzo AM, Epstein JI. Florid von Brunn nests mimicking urothelial carcinoma: A morphologic and immunohistochemical comparison to the nested variant of urothelial carcinoma. *Am J Surg Pathol.* 2003; 27: 1243-1252. doi: 10.1097/00000478-200309000-00008
- 9. Drew PA, Furman J, Civantos F, Murphy WM. The nested variant of transitional cell carcinoma: An aggressive neoplasm with innocuous histology. *Mod Pathol.* 1996; 9: 989-994.
- 10. Paik SS, Park MH. The nested variant of transitional cell carcinoma of the urinary bladder. *Br J Urol.* 1996; 78: 793-794. doi: 10.1046/j.1464-410x.1996.24527.x



- 11. López-Beltrán A, Sauter G, Gasser T, Hartmann A, Schmitz-Dräger BJ. Infiltrating urothelialcarcinoma. In: Eble JN, Sauter G, Epstein JI, Sesterhenn IA, eds. *Pathology and Genetics of Tumours of the Urinary Sustem and Male Genital Organs*. Lyon, France: IARC Press; 2004: 93-109.
- 12. Veskimäe E, Espinos EL, Bruins HM, Yuan Y, Sylvester R, Kamat AM, et al. What is the prognostic and clinical importance of urothelial and nonurothelial histological variants of bladder cancerin predicting oncological outcomes in patients with muscle-invasiveand metastatic bladder cancer? A European Association of urology muscle invasive and metastatic bladder cancer guidelines panel systematic review. *Eur Urol Oncol.* 2019; 2(6): 625-642. doi: 10.1016/j.euo.2019.09.003
- 13. Veskimäe E, Espinos EL, Bruins HM, Yuan Y, Sylvester R, Kamat AM, et al. Outcomes of radical nephroureterectomy: A series from the upper tract urothelial carcinoma collaboration. *Cancer.* 2009;115: 1224-1233. doi: 10.1002/cncr.24135
- 14. Dominguez-Escrig JL, Peyronnet B, Seisen T, Bruins HM, Yuan CY, Babjuk M, et al. Potential benefit of lymph node dissection during radical nephroureterectomy for upper tract urothelial carcinoma: A systematic review by the european Association of Urology Guidelines panel on non-muscle-invasive bladder cancer. *Eur Urol Focus.* 2019; 5: 224-241. doi: 10.1016/j.euf.2017.09.015
- 15. Dong F, Xu T, Wang X, Shen Y, Zhang X, Chen S, et al. Lymph node dissection could bring survival benefits to patients diagnosed

- with clinically node-negative upper urinary tract urothelial cancer: a population-based, propensity scorematched study. *Int J ClinOncol.* 2019; 24: 296-305. doi: 10.1007/s10147-018-1356-6
- 16. Lenis AT, Donin NM, Faiena I, Salmasi A, Johnson DC, Drakaki A, et al. Role of surgical approach on lymph node dissection yield and survival in patients with upper tract urothelial carcinoma. *Urol Oncol.* 2018; 36: 9.e1-9.e9. doi: 10.1016/j.urolonc.2017.09.001
- 17. Tatsura H, Ogawa K, Sakata T, Okamura T. A nested variant of transitional cell carcinoma of the urinary bladder: a case report. *Jpn J Clin Oncol.* 2001; 31(6): 287-289.
- 18. Holmang S, Johansson SL. The nested variant of transitional cell carcinoma-a rare neoplasm with poor prognosis. *Scand J Urol Nephrol.* 2001; 35(2): 102-105.
- 19. Birtle A, Johnson M, Jones JCR, Dolling D, Bryan RT, et al. Adjuvant chemotherapy in upper tract urothelial carcinoma(the POUT trial): A phase 3, open-label, randomized controlled trial. *Lancet.* 2020; 395(10232): 1268-1277. doi: 10.1016/S0140-6736(20)30415-3
- 20. Seisen T, Krasnow RE, Bellmunt J, Rouprêt M, Leow JJ, Lipsitz SR. Effectiveness of adjuvant chemotherapy after radical nephroureterectomy for locally advanced and/or positive regional lymph node upper tract urothelial carcinoma. *J Clin Oncol.* 2017; 35(8): 852-860. doi: 10.1200/JCO.2016.69.4141